

A 3 month-old male presents unconscious with atonal breathing and a heart rate of 50/min. You should:

- A. provide rescue breaths.
- B. initiate chest compressions.
- C. determine the blood pressure.
- D. perform 5 chest thrusts.

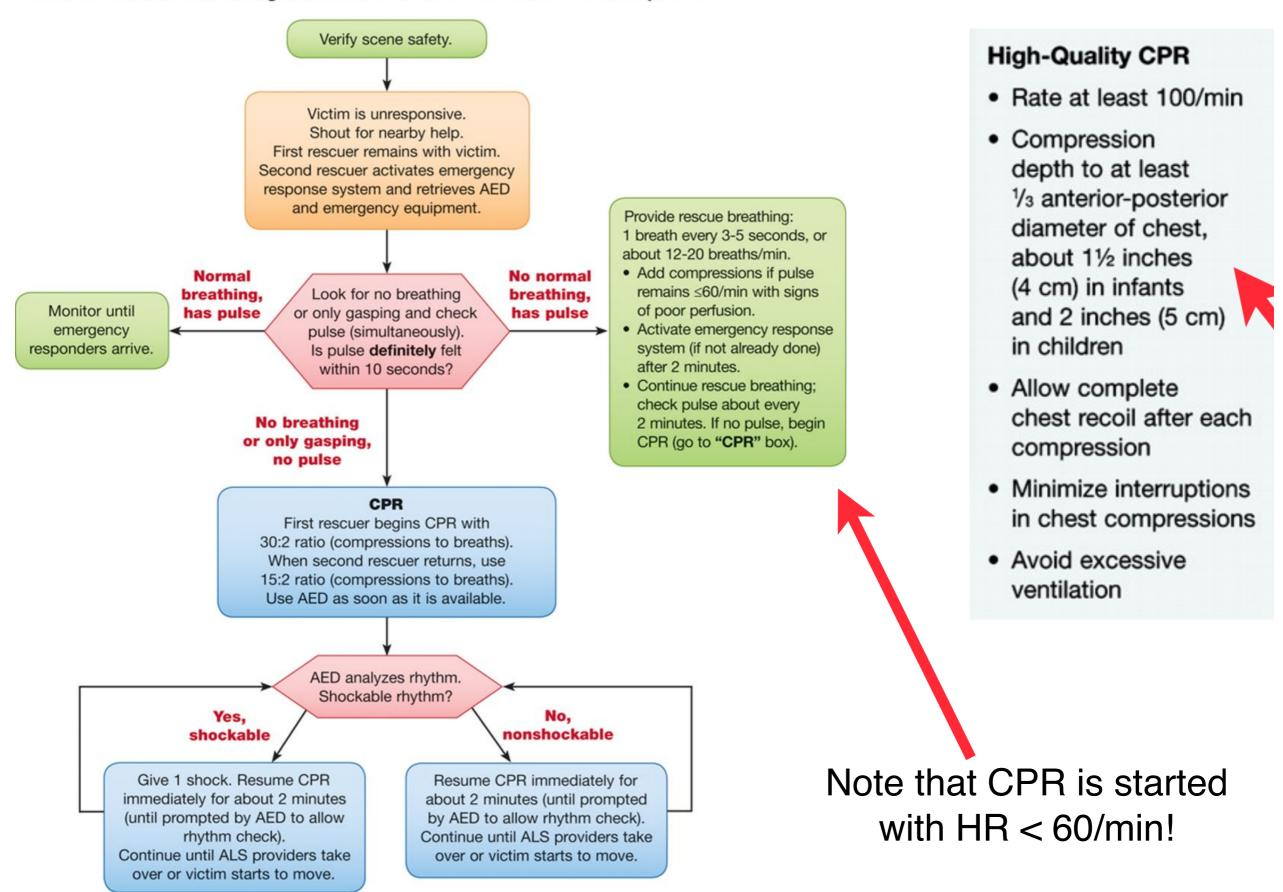

#### BLS Healthcare Provider Pediatric Cardiac Arrest Algorithm for the Single Rescuer—2015 Update

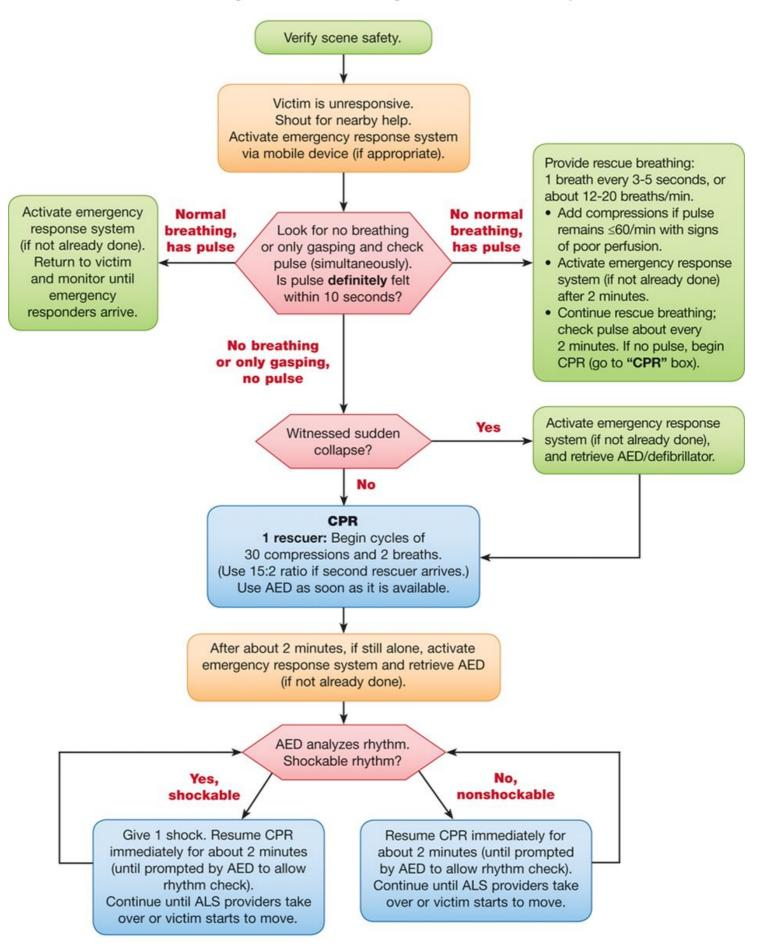

A 10 month-old male presents in mild distress and slight inspiratory stridor after swallowing a marble. You should:

- A. administer 5 chest thrusts.
- B. perform 30 chest compressions.
- C. perform the Heimlich maneuver.
- D. administer blow-by oxygen.

#### Peds FBAO: Conscious

- Mild? Do Nothing!
  - OK, if you want to do something, administer blow-by oxygen as long as it does not agitate the patient!
- Severe? Do Something!

A 8 month-old male presents conscious, cyanotic, and apneic after swallowing a grape. You should:

- A. administer 5 chest thrusts.
- B. perform 30 chest compressions.
- C. perform the Heimlich maneuver.
- D. administer blow-by oxygen.

#### Peds FBAO: Conscious

- Severe FBAO:
  - Child: Heimlich maneuver till object dislodged
  - Infant: repeated cycles of 5 back blows & 5 chest thrusts till object dislodged
- Pt goers unresponsive?

A 8 month-old male presents conscious, cyanotic, and apneic with a FBAO. He suddenly becomes unconscious. You should:

- A. administer 5 back blows.
- B. perform 30 chest compressions.
- C. perform a finger sweep.
- D. ventilate with a BVM.

### Peds FBAO: Unconscious

- If patient becomes/presents unresponsive with FBAO:
  - CPR (no pulse check required)
  - After 30 compressions, open airway, look for FBAO
    - See it? Remove it!
  - Attempt 2 breaths, then continue cycle



# Finger Sweep

- When?
- Blind finger sweep = never.
- See the object? Perform a finger sweep.

#### ALTE: NIH Definition

"An apparent life-threatening event (ALTE) is defined as an episode that is frightening to the observer and is characterized by some combination of apnea (central or obstructive), color change (cyanotic, pallid, erythematous or plethoric) change in muscle tone (usually diminished), and choking or gagging. In some cases, the observer fears that the infant has died."